

DREW BREEES' INJURIES

**Collapsed lung
(pneumothorax)**

Normal lung

**Ribs:
Multiple
fractures on
both sides**

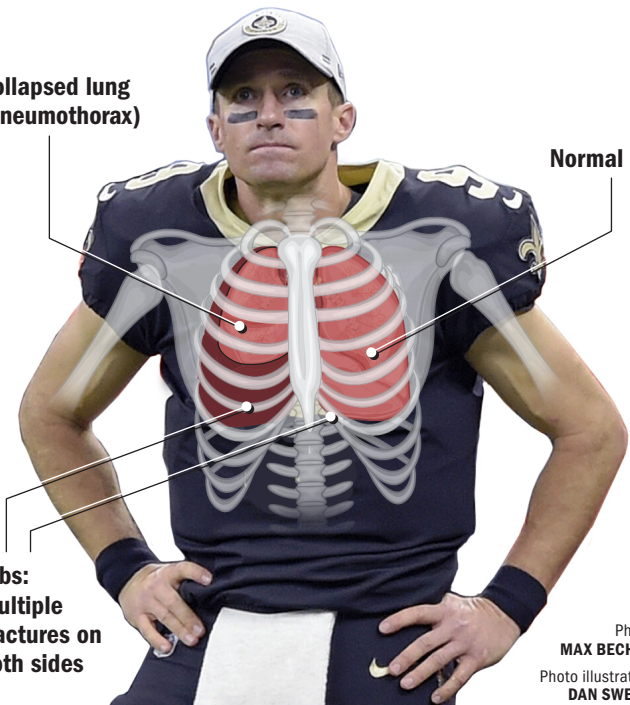

Photo by
MAX BECHERER

Photo illustration by
DAN SWENSON